

Rare Anatomical Variety of the Right Hepatic Artery

Issam Hamrerras^{1,2*}

¹Department of Surgery General, Eddarak Hospital, Zagora, Morocco.

²Hassan II University, Faculty of Medicine and Pharmacy Casablanca, Morocco

***Corresponding Author:** Issam Hamrerras, Department of Surgery General, Eddarak Hospital, Zagora, Morocco, Tel: +212642638432, E-mail: issamhamrerras@yahoo.fr

Citation: Issam Hamrerras (2021) Rare Anatomical Variety of the Right Hepatic Artery. Technolock J Med 1: 1-11

Copyright: © 2021 Issam Hamrerras. This is an open-access article distributed under the terms of Creative Commons Attribution License, which permits unrestricted use, distribution, and reproduction in any medium, provided the original author and source are credited.

ABSTRACT

A 45-year-old lady who presents with pain in the right hypochondrium, without jaundice. Abdominal ultrasound showed a lithiasis of the gallbladder, without dilation of the main bile ducts. The liver function tests were normal. The indication for cholecystectomy was asked. Laparoscopic surgical exploration revealed a lithiasis of the gallbladder, with the presence of an anatomical variety of the right hepatic artery which is extra hepatic and which passes over the left edge of the gallbladder to penetrate inside the liver at segment 4 level apart from hepatic salvation. A dissection of the right hepatic artery relative to the gallbladder and laparoscopic cholecystectomy was performed.

The origin of hepatic arteries was standard in 72% and aberrant in 28% livers (1). Arterial anatomical variants predominated in males, but this predominance was not significantly related to gender (2). Variation in the right hepatic artery was found in 11.1%. Wide variability in hepatic arterial anatomy was observed, many of which could not be included in current classification systems.

Keywords: Engineering, COVID-19, Pandemic, Performance, Machine Learning, Convolutional Neural Network (CNN)

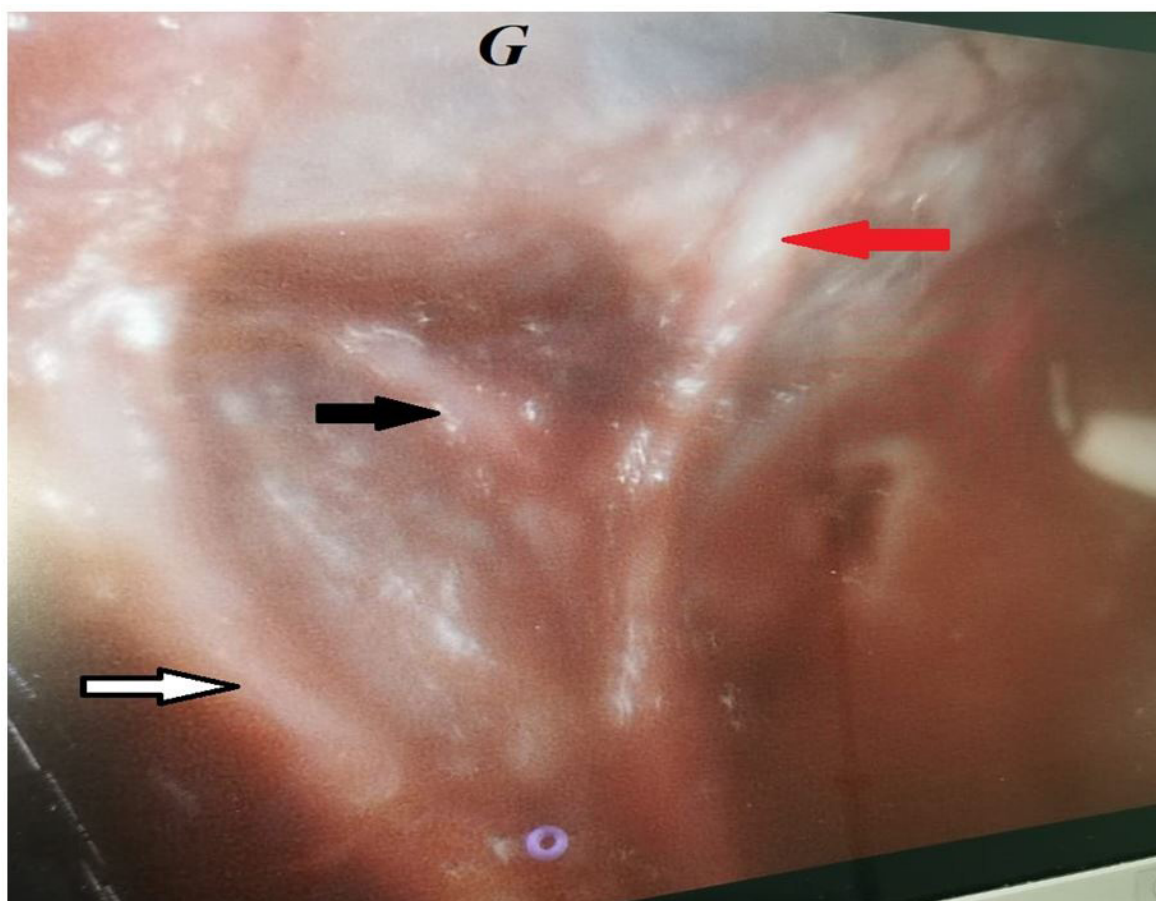

Image: Red Arrow: hepatic artery, black arrow: cystic artery, white arrow: cystic duct, G: Gallbladder.

Figure 1: Anatomical Variety of the Right Hepatic Artery

References

1. Garg, Shallu, Daisy Sahni, Thakur Deen, Anjali Aggarwal et al. (2020) "Anatomy of the hepatic arteries and their extrahepatic branches in the human liver: A cadaveric study." *Annals of Anatomy-Anatomischer Anzeiger* 227: 151409.
2. Sonhaye, Lantam, Gbandé, Pihou, Kolou, et al. (2019) Descriptive and analytical study of the anatomical variants of the arterial vascularization of the liver with a multi-detector scanner. *African J Med Imaging* 10: 4